

Case Report

Segmental arch mechanics in Angle's Class I malocclusion with crowding: A case report

Archana M^{1,*}, Muhamed Shaloob K M¹, Mohamed Nayaz V P¹, Muhamed Raheesh¹, Fathima Arzu T P¹

¹Dept. of Orthodontics, MES Dental College, Perintalmanna, Kerala, India



ARTICLE INFO	A B S T R A C T
Article history: Received 04-02-2022 Accepted 02-03-2022 Available online 31-03-2022	An 18-year-old male presented with ectopically erupted upper and lower canines and Class I molar relation. First premolar extraction was planned to correct ectopic position of canines. Segmental 0.017×0.025 " titanium molybdenum alloy (TMA) T-loop was used to retract the canines into an ideal position in the upper arch. After treatment, ectopically erupted canines were corrected, bilateral Class I molar connection was maintained, and incisor inclination was improved. At the end of treatment, the patient showed an
Keywords:	improved smile.

This is an Open Access (OA) journal, and articles are distributed under the terms of the Creative Commons Attribution-NonCommercial-ShareAlike 4.0 License, which allows others to remix, tweak, and build upon the work non-commercially, as long as appropriate credit is given and the new creations are licensed under the identical terms.

For reprints contact: reprint@ipinnovative.com

1. Introduction

Segmental arch

Differential closure

T loop

The retraction of the anterior teeth is an important part of fixed orthodontic appliance treatment. For the function, aesthetics, and stability of orthodontics, three-dimensional regulation of anterior tooth movement and precise positioning of teeth are required.^{1–5} Individual canine retraction is the best option for patients with severe crowding, according to orthodontists[.]. When the canine is retracted using an appliance which applies forces buccally, the first order rotation must be considered for any unwanted movement. This cause the canine to move distally but also rotate mesio-distally due to a moment created. To counteract this moment a lingual attachment to the canine can be used. Thus, the resultant force will pass through the centre of resistance and thus an ideal bodily movement of the canine.^{6–12}

Differential closure of extraction space in orthodontics is determined by situations that necessitate a precise analysis

* Corresponding author.

of the lingering issues. For the retraction of anterior teeth in maximum anchoring instances, segmental mechanics is frequently used. There are many advantages for segmental mechanics and T-loop is commonly used in this technique for the space closure. In the literature, there are few methods for the attachment of T-loops which includes attachment to Burstone's canine bracket or to the crimpable cross-tubes or to the crimpable double tubes or the prefabricated crimpable cross tubes from Ortho Technology attached to the anterior segment. All of these solutions necessitated new inventories, which increased overhead costs. This article, on the other side, focuses on a simple method for securing T-loops to the anterior segment for retraction in day-to-day clinical practise.

2. Case Report

An 18 -year-old male patient in the permanent dentition presented with the chief complaint of irregularly placed upper and lower front teeth. The patient had mesocephalic head, mesoprosopic facial form with a mild convex profile, and competent lips. The patient had Angle's class

E-mail address: archanamohankumar1025@gmail.com (Archana M).

I molar relation. On skeletal class I jaw bases with horizontal growth, cephalometric examination revealed an orthognathic maxilla and mandible with proclined upper and lower anterior teeth. The patient had labially placed 13, 23, 33, 43 and lingually placed 12, 22, 32, 42. There were crossbites in relation to upper right and left lateral incisor. The overbite was 3 mm, with a 2 mm overjet. The maxillary midline had shifted 1 mm to the right from the facial midline. Carey's arch perimeter analysis showed 11 mm of tooth material excess in maxillary arch and 10 mm of tooth material excess in lower arch.

2.1. Treatment objectives

- 1. Creating space for correction of crowding through extraction.
- 2. Correction of displaced tooth.
- 3. Alignment of arches.
- 4. Midline shift correction.

2.2. Treatment plan

Following a comprehensive clinical and database analysis, a treatment plan involving extraction of the upper and lower first premolars with maximum anchorage protocol to achieve a symmetrical buccal occlusion, coinciding midlines, appropriate overjet, and adequate retraction of the proclined upper and lower anteriors was planned. To enhance the anchorage, transpalatal arch in the maxilla and lingual arch in mandible was given along with the T-loop.

2.3. Treatment progress

Segmental arch mechanics involving T-loop in upper arch and lower arch were followed. Preadjusted edgewise appliance with 0.022 slot MBT prescription (Ormco Mini 2000 brackets) was used. Alignment and levelling of anchor teeth were done with progressive archwire change. After alignment and levelling of anchor teeth, sectional 0.019×0.025 " stainless steel arch wires placed in posterior segments and segmented 0.017×0.025 " titanium molybdenum alloy (TMA) T-loop were employed at the bracket of ectopic canine and accessory molar tube. At subsequent appointments, the T-loop was activated by 3 mm. The distal arm was pulled and cinched distal to the first molar to activate it. The canines started moving distally, and complete retraction of individual canines was achieved in a period of 5 months.

After individual canine retraction, alignment, and levelling in both dentitions was accomplished with the following archwire sequence:

- 1. 0.016" nickel titanium arch wires
- 2. 0.016×0.022 " nickel titanium arch wires
- 3. 0.017×0.025 " stainless steel arch wires
- 4. 0.019×0.025 " stainless steel arch wires

3. Treatment Results

The patients' smiles improved significantly as a result of the treatment. Maxillary and mandibular anterior teeth proclination with the crowding was corrected with good maintenance of the buccal occlusion, and Class I molar relation bilaterally maintained throughout the treatment with correction of the overjet and overbite. The maxillary and mandibular incisors were properly inclined after treatment, as evidenced by intraoral images and a lateral cephalogram. Protrusion of the maxillary and mandibular anterior teeth was corrected, and a Class I molar relationship, and an overjet and overbite, were maintained (Figures 4 and 5). The inclination of the upper incisors to the SN plane had decreased from 36 to 22 degrees, whereas the inclination of the lower incisors to the SN plane had decreased from 45 to 28 degrees. The movement of the maxillary and mandibular incisors contributed to correction of the soft tissue profile, and mentalis strain. The panoramic radiographs showed adequate root parallelism in both upper and lower arches.

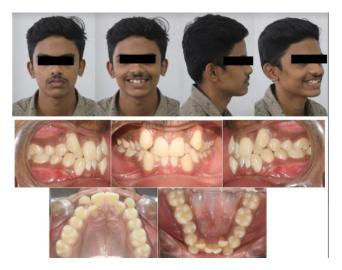

Fig. 1: Pre-treatment extra oral and intraoral photographs

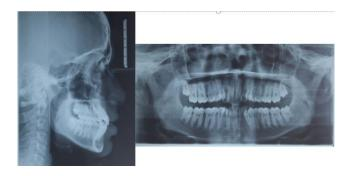

Fig. 2: Pretreatment radiographs

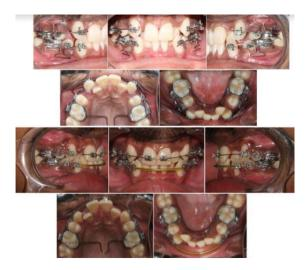

Fig. 3: Treatment progress

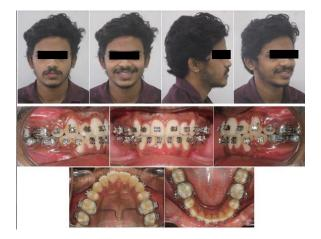

Fig. 4: Post treatment extra oral and intraoral photographs

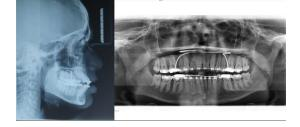

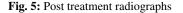

4. Discussion

The T-loop has been recognized as an effective means to achieve desired tooth movement by differential moments between the anterior and posterior segments. The use of TMA wire and increase in the wire length help in reducing the load-deflection rate. Incorporating adequate alpha and beta bends to the loop can give rise to ideal moment to force ratio required for the tooth movement. As there is no sliding of the wire in between the brackets, the friction is not involved and hence helps with the anchorage control during the initial canine retraction. Although temporary anchorage devices have been widely used for anchorage reinforcement, there are unpredictable factors such as anatomical limitations and the possibility of failure. The Tloop, on the other hand, allows for accurate and predictable tooth movement control. The T-loop with a symmetric shape could be used to achieve a moment differential. As the extraction spaces close, maintaining the moment differential enhances anchoring control and force system predictability.

5. Conclusion

Precisely made T-loop produces the ideal moment-force ration for controlled tooth movement in all the three dimensions. Differential moments can be generated using T-loops which help in augmenting the anchorage. In conclusion, segmented 0.017×0.025 " TMA T-loop is very useful in patients with extreme crowding and in cases requiring maximum anchorage.

6. Conflict of Interest

The authors declare that there is no conflict of interest.

7. Source of Funding

None.

References

- Braun S, Sjursen RC, Legan HL. On the management of extraction sites. *Am J Orthod Dentofacial Orthop*. 1997;112(6):645–55. doi:10.1016/s0889-5406(97)70230-0.
- Felemban NH, Al-Sulaimani FF, Murshid ZA, Hassan AH. En masse retraction versus two-step retraction of anterior teeth in extraction treatment of bimaxillary protrusion. *J Orthod Sci.* 2013;2(1):28–37. doi:10.4103/2278-0203.110330.
- Farooq FN, Mithun K, Hegde G, Rai R, Shetty NK. Individual Canine Retraction Using Modified Segmental Mechanics. *Scientific Arch Dent Sci.* 2020;3(2):10–2.
- Pacheco MR, Jansen WC, Oliveira DD. The role of friction in orthodontics. *Dent Press J Orthod*. 2012;17(2):170–7.
- Rossouw EP. Friction: An overview. Semin Orthod. 2003;9(4):218– 22. doi:10.1016/j.sodo.2003.08.002.
- Burstone CJ, Koenig HA. Optimizing anterior and canine retraction. *Am J Orthod*. 1976;70(1):1–20. doi:10.1016/0002-9416(76)90257-8.
- Burstone CJ. The segmental arch approach to space closure. Am J Orthod. 1982;82(5):361–78. doi:10.1016/0002-9416(82)90185-3.
- Mulligan TF. Common sense mechanics. J Clin Orthod. 1980;14(5):336–42.
- Mishra HA, Mishra RK. An approach with hybrid segmental mechanics. J Clin Diagn Res. 2016;10(6):18–21. doi:10.7860/JCDR/2016/16794.8041.
- Vaidya M, Jyothikiran H, Raghunath N, Pai P. Extraction versus nonextraction: A retrospective study. *Int J Orthod Rehabil*. 2018;9(1):23– 6. doi:10.4103/ijor.ijor_40_17.
- 11. Sanjay N, Rajesh RN, Scindia R, Ajith SD. Space closure with loop mechanics for treatment of bimaxillary protrusion: A case report. *J Int Oral Health*. 2015;7(5):65–72.
- Matsui S, Otsuka Y, Kobayashi S, Ogawa S, Kanegae H. Timesaving closing loops for anterior retraction. J Clin Orthod. 2002;36(1):38–41.

Author biography

Archana M, Post Graduate Student

Muhamed Shaloob K M, Professor

Mohamed Nayaz V P, Senior Lecturer

Muhamed Raheesh, Senior Lecturer

Fathima Arzu T P, Former Post Graduate Student

Cite this article: Archana M, Muhamed Shaloob K M, Mohamed Nayaz V P, Raheesh M, Fathima Arzu T P. Segmental arch mechanics in Angle's Class I malocclusion with crowding: A case report. *IP Indian J Orthod Dentofacial Res* 2020;8(1):46-49.